# What is the best diagnosis?

- A. Blue nevus
- B. Tattoo
- C. Malignant melanoma
- D. Dermatofibroma
- E. Sclerotic fibroma

# Dermatofibroma with early sclerosing hemangioma features

Iron Stain



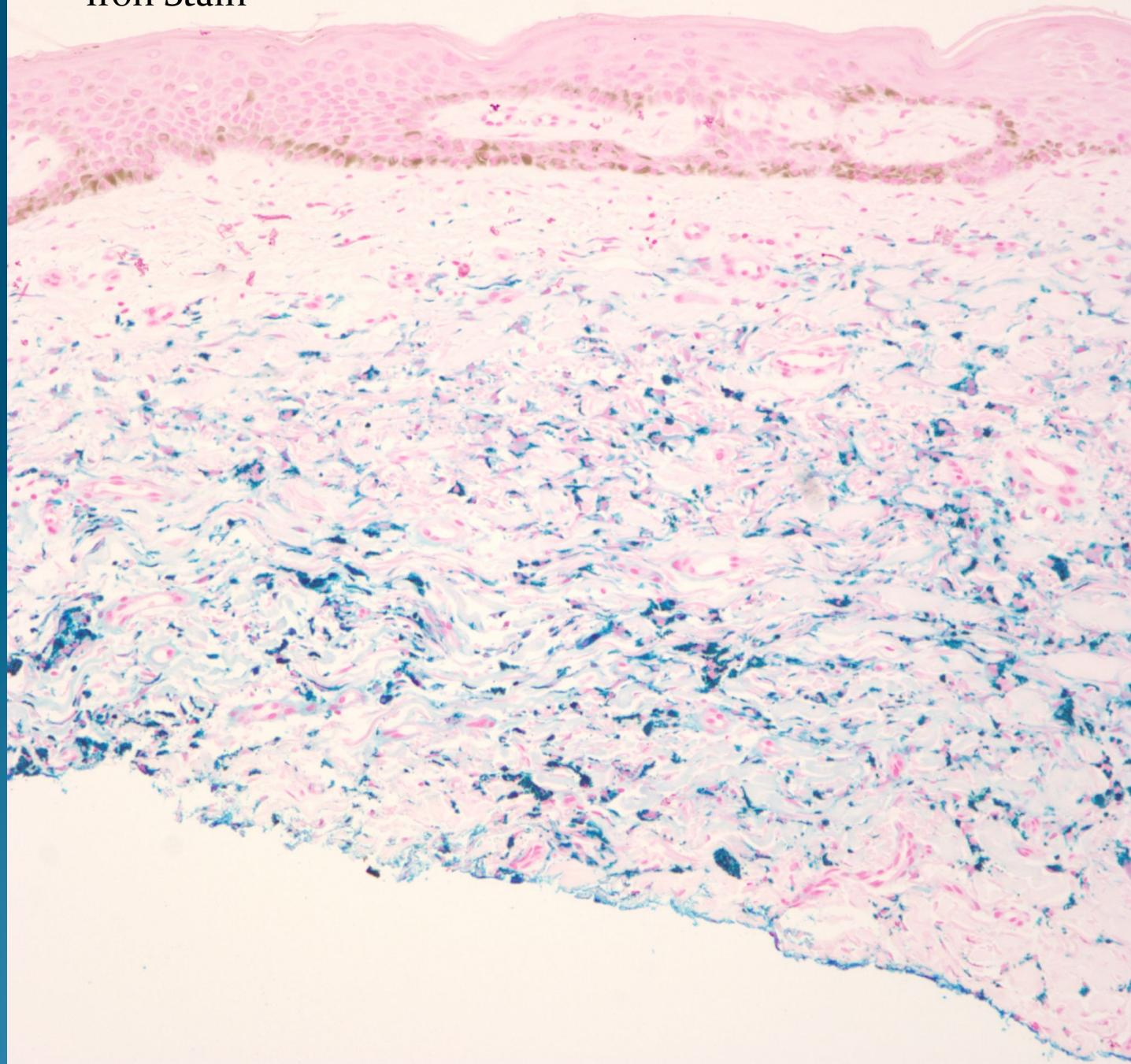

# Pearls



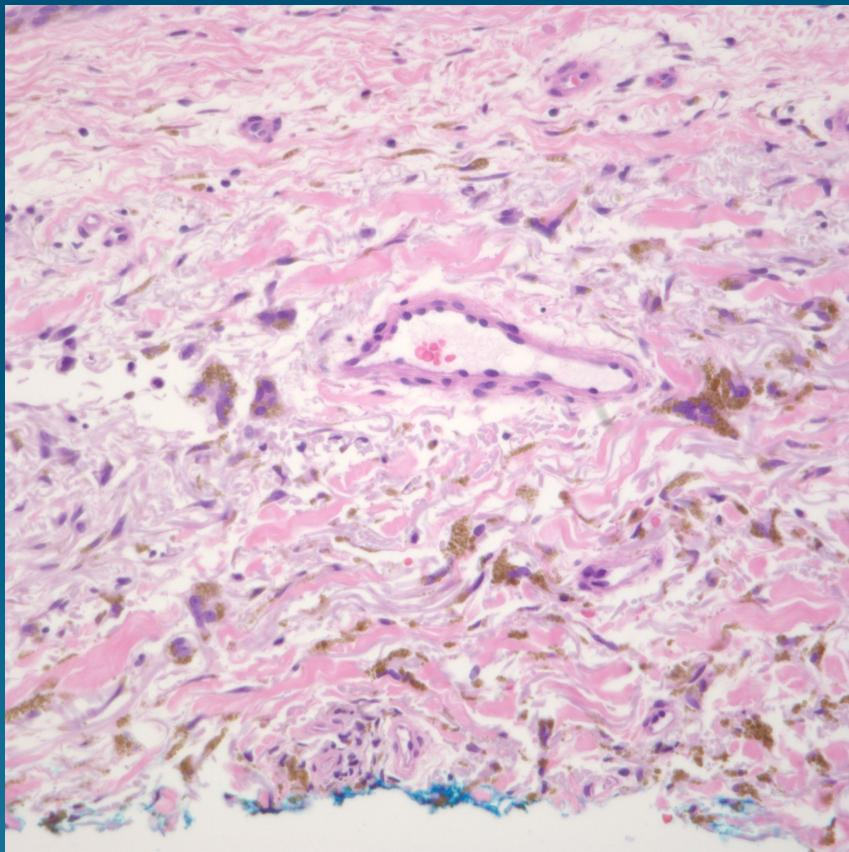

- Bland spindle cells with numerous hemosiderin laden macrophages
- Look for collagen entrapment and Touton-type giant cells
- Confirm hemosiderin with Iron stain